

Sunday, 19 July 2009

Erythema Multiforme (EM)

Background

- Described in 1866 by Ferdinand Von Hebra as an acute self limiting skin disease distributed on the extremities with typical often recurrent concentric target lesions
- Stevens-Johnson syndrome (SJS) was considered an extreme form of EM for many years while toxic epidermal necrolysis (TEN) was considered a different entity
- In 1993, a consensus definition and classification was proposed based on photographic atlas and extent of body surface area involvement
- Essentially SJS and TEN are considered variant of a single disease entity while EM is now considered a different disease entity



Sunday, 19 July 2009

EM

Classified into major and minor

- Minor-typical target lesions or raised oedematous papules distributed acrally
- Major-typical target lesions, raised oedematous papules distributed acrally with involvement of one or more mucus membranes or epidermal detachment less than 10% of TBA



Sunday, 19 July 2009

SJS/Toxic epidermal necrolysis (TEN)

- Characterised by widespread blisters predominant on the trunk and face presenting with erythematous and oedematous or pruritic macules and one or more mucus membranes erosion.
- There may be epidermal detachment usually less than 1% of total body surface area for SJS and 30% or more for TEN



Sunday, 19 July 2009

Pathophysiology

- Appears to involve hypersensitivity reactions triggered by a variety stimuli particularly viral, bacterial or chemical agents
- A major cause is herpes virus especially recent or recurrent infection



Sunday, 19 July 2009

Epidemiology

- Global incidence is estimated to be between 0.01-1%
- Male are more affected than females (ratio ranges from 3:2 to 2:1)
- All ages are affected- peak 2nd to 4th decade of life
- 20% in children and adolescents
- Rare under 3 years and over 50 years
- SJS and TEN have equal incidence in males and females



Sunday, 19 July 2009

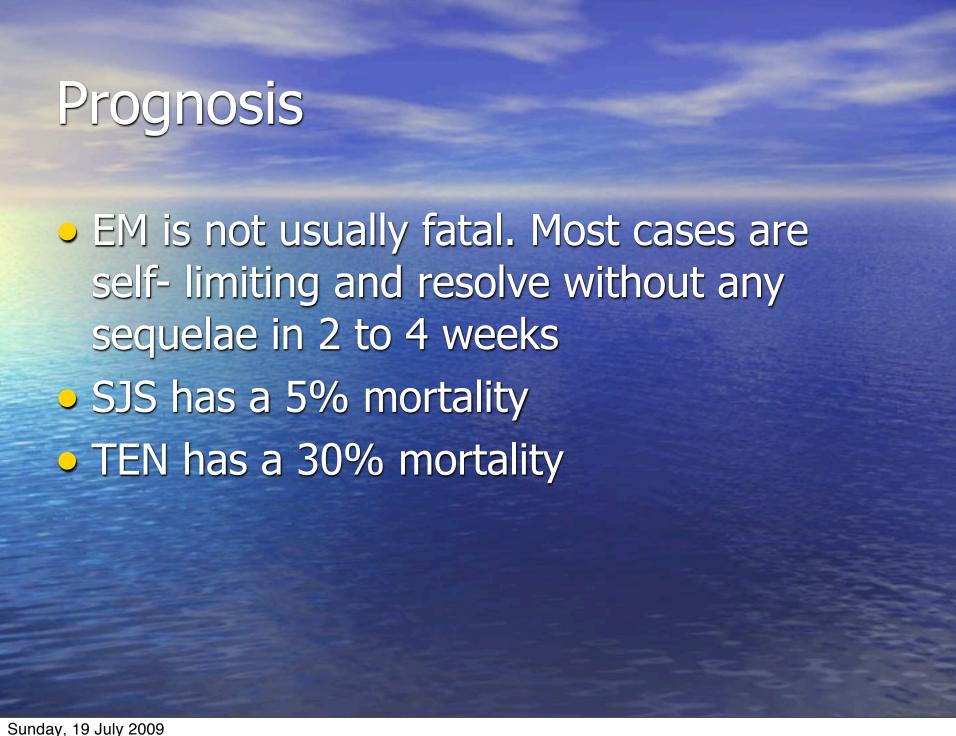



Sunday, 19 July 2009

Causative agents

- 50% idiopathic
- EM, SJS and TEN linked to drugs
- Infection-common in children
- Herpes is common in younger patients and is associated with recurrent EM



Sunday, 19 July 2009

Infection

Viral

- Herpes simplex 1 and 2
- Adenovirus
- Coxsackie virus
- Echovirus
- Enterovirus
- Epstein-barr
- Hepatitis A and B
- Measles
- Varicella
- Influenza
- Mumps
- polio



Sunday, 19 July 2009

bacterial

- Mycoplasma
- Proteus
- Salmonella
- TB
- Vibrio parahaemolyticus
- Psittacosis
- Cat scratch dx
- Brucella
- Tularaemia
- Gonorrhoea
- Typhoid
- Diphtheria
- LGV
- Cholera
- Yersinia enterocoliticus



Sunday, 19 July 2009

Causes-continued

Fungal

- Histoplasmosis
- Coccidiodes species

Post vaccination

- BCG
- Oral polio
- Tetanus/diphtheria



Sunday, 19 July 2009

Causes

Drugs

Sulphonamide

NSAIDS

Anticonvulsants

Barbiturates

Anti TB drugs

Antibiotics

Pyrazolones

- Malignancy
- Hormonal disorders
- Collagen diseases
- Immune disorders (sarcoidosis, vasculitis, transient selective C4 deficiency
- Physical/Mechanical

Tattooing

Radiotherapy

Cold

sunlight



Sunday, 19 July 2009

Differential diagnosis

- Behcet's syndrome
- Collagen dx
- Dermatitis herpetiformis
- Drug eruptions
- Figurate erythema
- Granuloma anulare
- Lichen planus
- Meningococcaemia
- Mucocutaneous lymph node syndrome
- Necrotising vasculitis
- Pemphygoid
- Recurrent aphthus ulcer
- Secondary syphilis
- Urticaria



Sunday, 19 July 2009

Investigations

These are non-specific

- Raised WCC
- Raised eosinophils (usually >1000/mm3
- Raised ESR –non-specific
- U&E, LFT may be deranged and indicate organ involvement
- Blood cultures in severe cases
- Herpes simplex virus (HSV) antigen may be detected in keratocytes by immunoflorescence
- HSV DNA may be detected by PCR
- CXR in suspected chest infection
- Skin biopsy in equivocal cases



Sunday, 19 July 2009

Treatment in the ED

Usually symptomatic

- Analgesics-NSAIDS
- Cold compress
- Topical steroids
- Oral soothing agents-saline gargles, viscous lidocaine
- Fluid replacement and monitoring
- Empirical antibiotics if infection suspected but prophylactic antibiotic discouraged
- Avoid systemic corticosteroids as prognosis not improved (controversial)
- Treat underlying cause, remove causative agent if identified
- Give acyclovir for herpes-induced EM
- Refer as necessary (dermatology, ICU, paediatrics etc)



Sunday, 19 July 2009

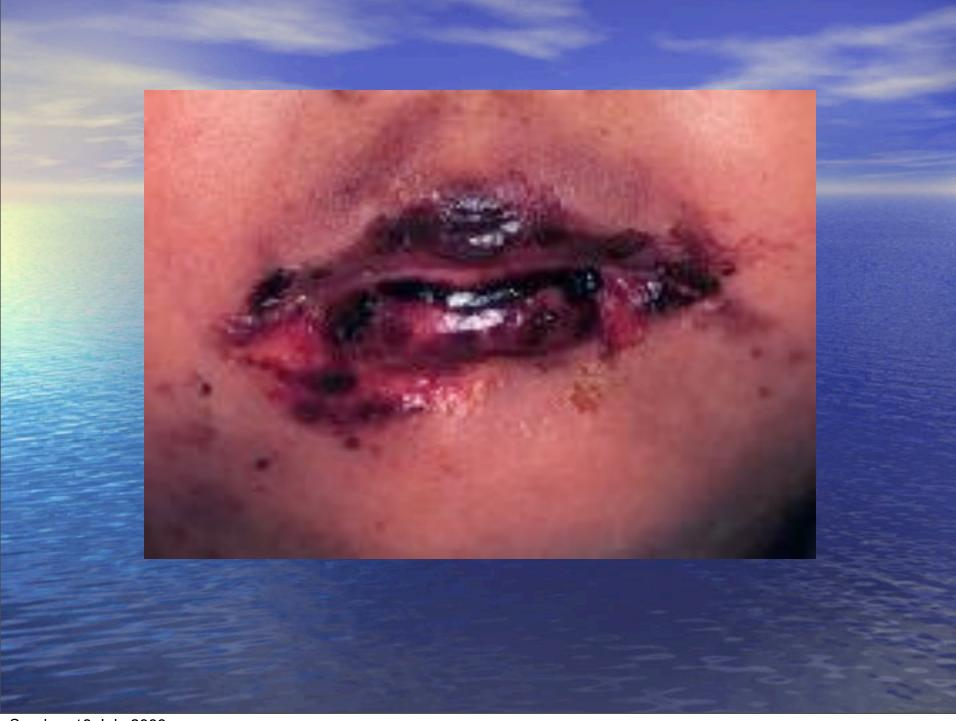

Sunday, 19 July 2009



Sunday, 19 July 2009

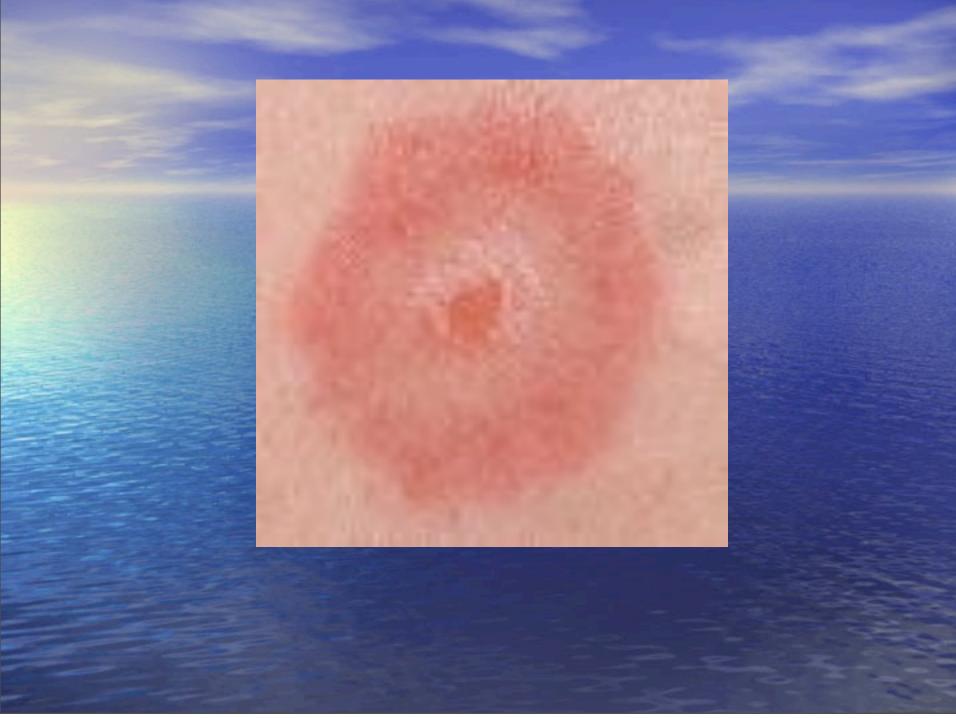

Sunday, 19 July 2009



Sunday, 19 July 2009

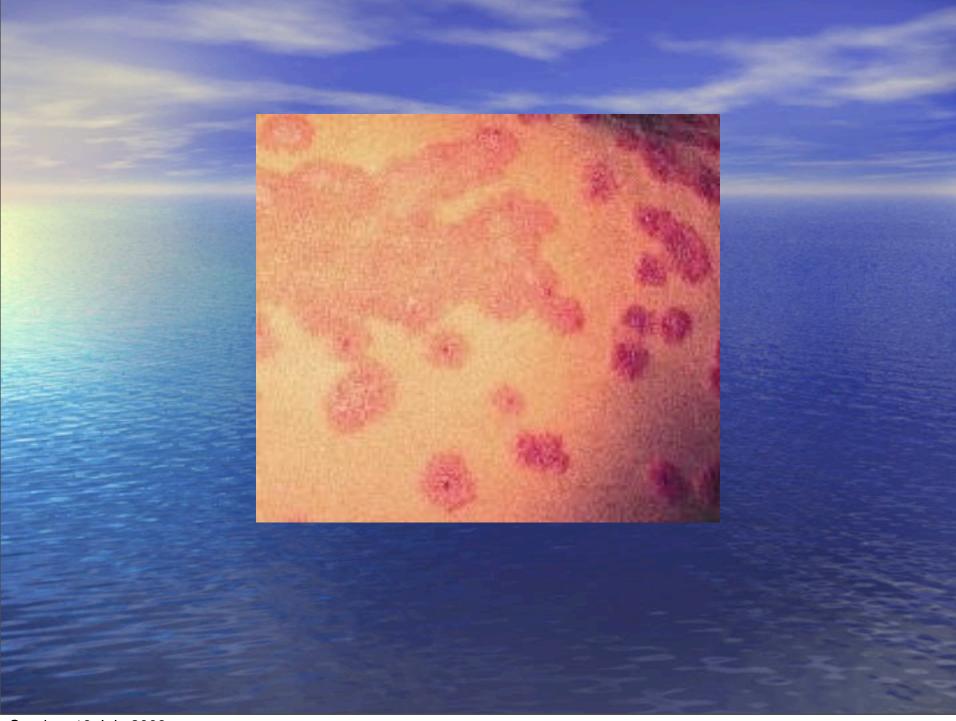

Sunday, 19 July 2009



Sunday, 19 July 2009

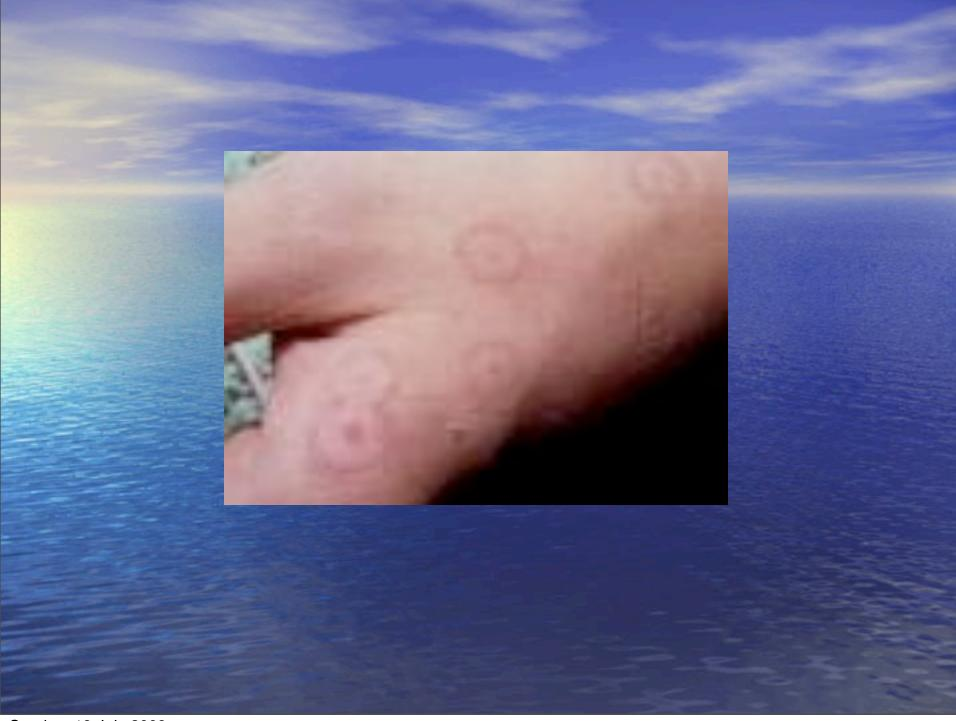

Sunday, 19 July 2009



Sunday, 19 July 2009

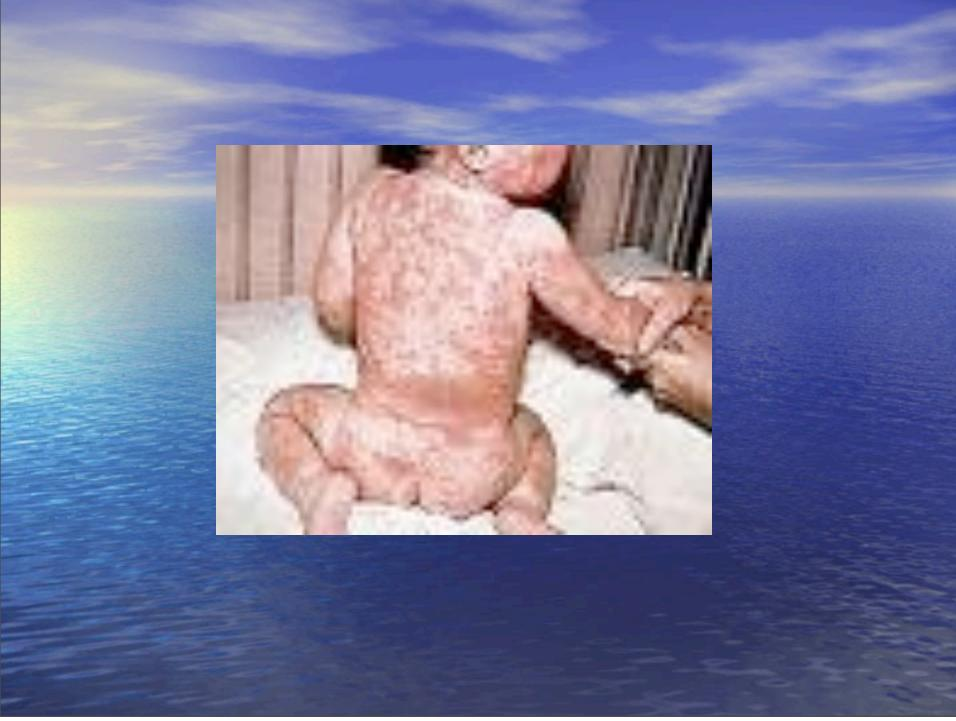

Sunday, 19 July 2009



Sunday, 19 July 2009

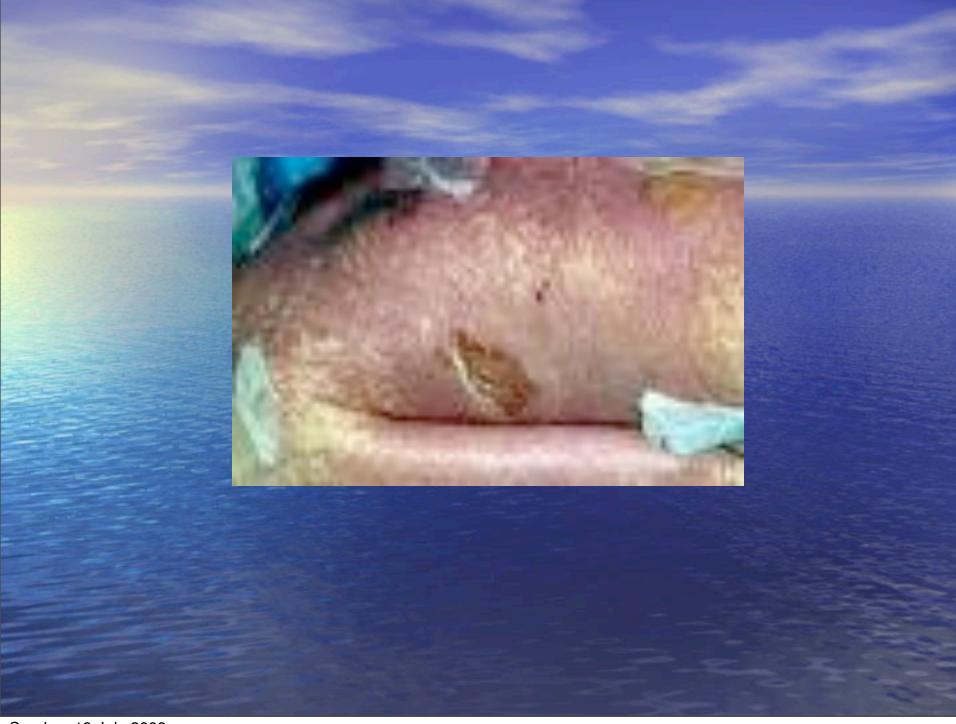

Sunday, 19 July 2009



Sunday, 19 July 2009

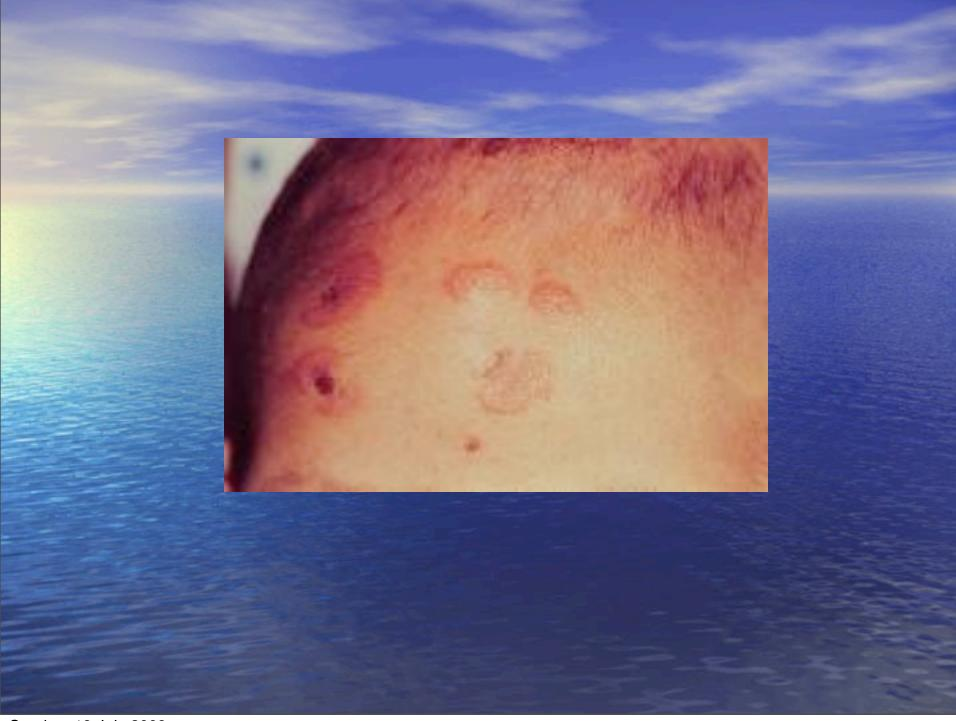

Sunday, 19 July 2009



Sunday, 19 July 2009

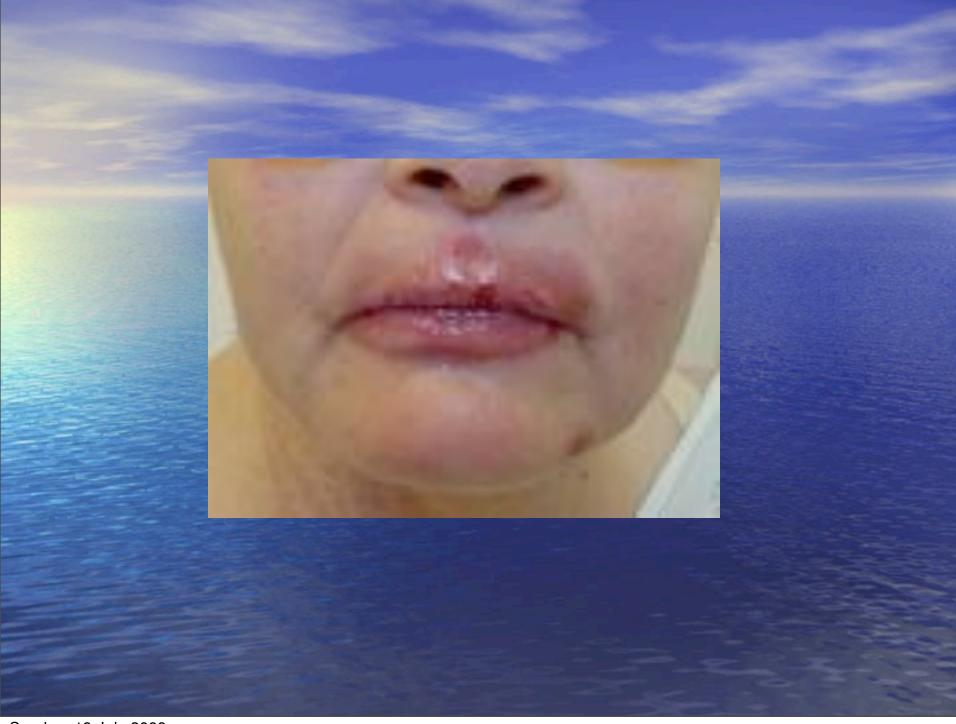

Sunday, 19 July 2009