Spontaneous pneumothorax.

Causes

BTS Guidelines (<a href="http://www.brit\_thoracic.org.uk/">http://www.brit\_thoracic.org.uk/</a>)

To be able to aspirate a pneumothorax and insert a intercostal drain using open and closed (Seldinger) techniques

<u>PleuralDiseaseSpontaneous.pdf</u>		

<u>PleuralDiseaseSpontaneous.pdf</u>		

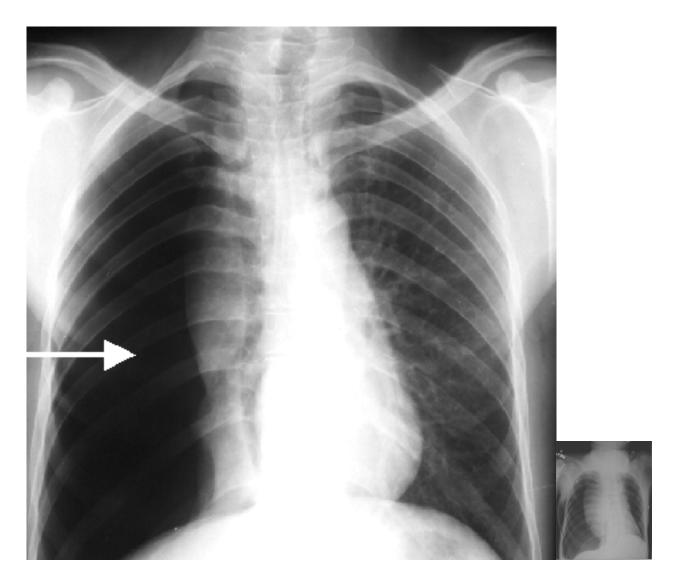

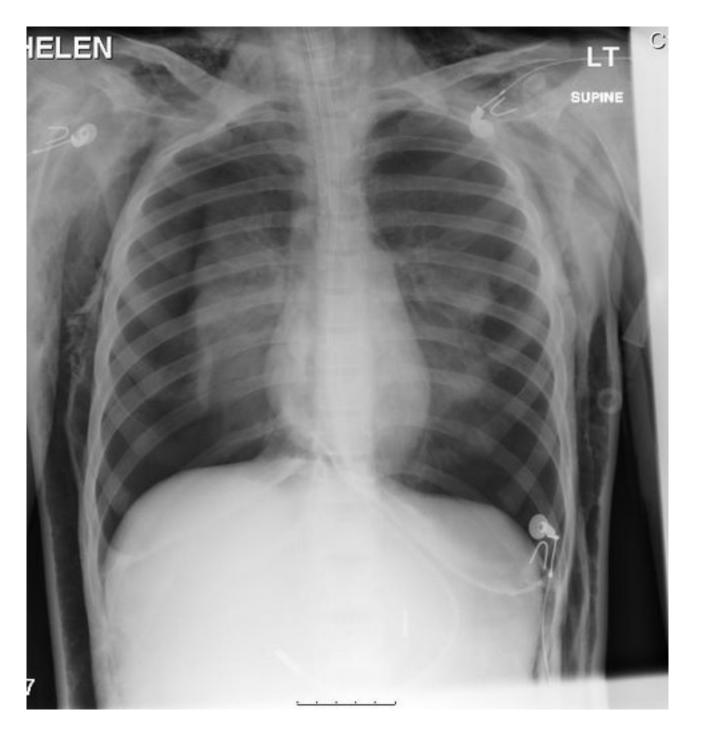

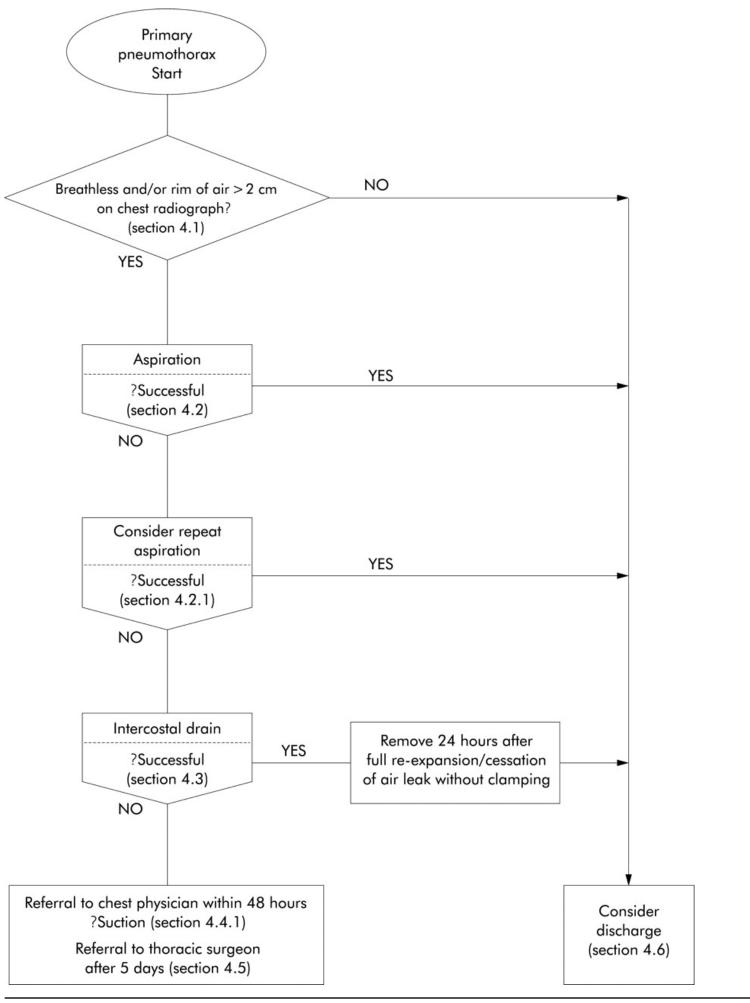

Your SHO comes over to ask you to assist him with chest drain insertion. He has a 25 year old man with acute chest pain since yesterday, no history of trauma and a pneumothorax on his X-ray.

List 6 indications for chest drain insertion? 3 points

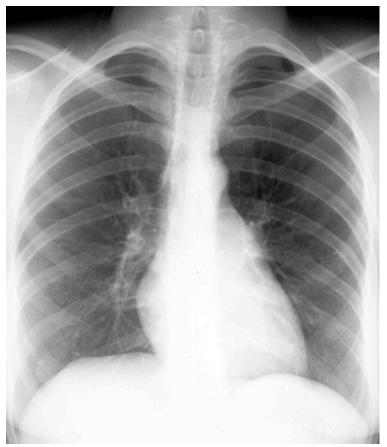

What are the A@&E treatment options for such a patient? 3 points

This is the pt CXr. What would you tell the SHO? 2 points

What advice would you give to pt discharged after a diagnosis of a spontantaneous pneumothorax? 2 points

