HIV AND SKIN DISEASE

INFECTION WITH HIV - SEROCON-VERSION ILLNESS

About two to four weeks after exposure and infection with the HIV



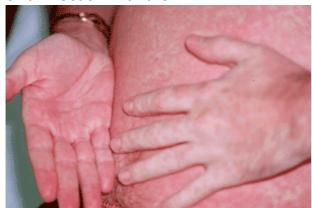

OTHER INFECTIONS ASSOCIATED WITH HIV

VIRAL INFECTIONS

Herpes Simplex



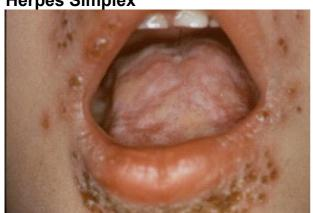

Herpes Zoster (Shingles)



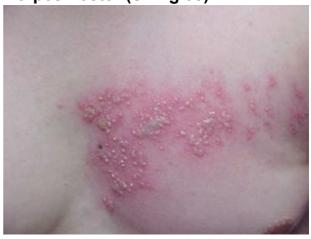

Molluscum Contagiosum



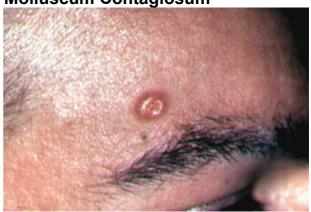

Warts



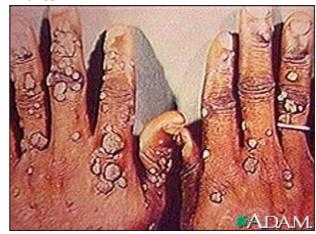

Oral 'Hairy' Leukoplakia



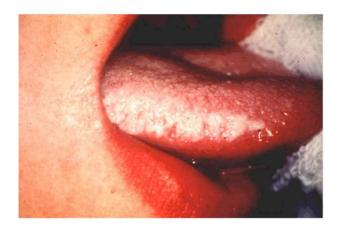

FUNGAL INFECTIONS

Oral Candidiasis 'Thrush'



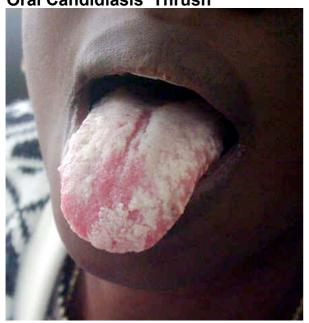

Tinea



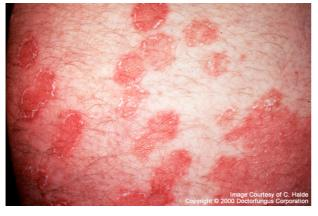

Bacterial Infections

SKIN CANCER

Kaposi's Sarcoma



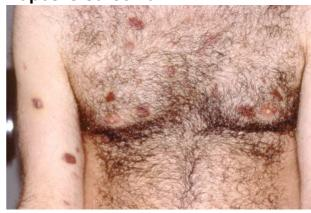

OTHER SKIN CANCERS

Melanoma



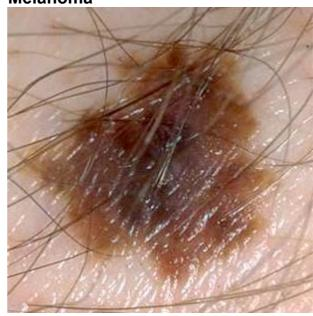

OTHER SKIN DISEASES

Dry Itchy Skin

Seborrhoeic Dermatitis



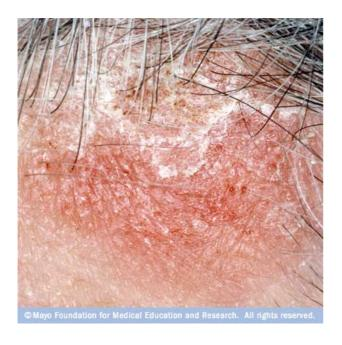

Psoriasis

Hives



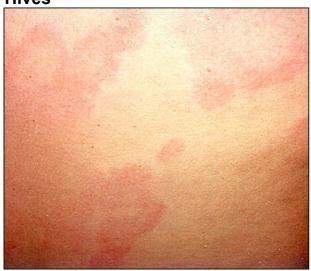

Exaggerated Reactions to Insect Bites (Papular Urticaria)

Folliculitis (eosinophilic)



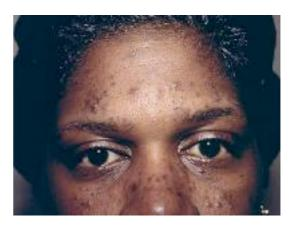

DRUG RELATED SYMPTOMS

DRUG RASHES

Drug Rashes are around 100 times more common, Nevirapine, efavirenz, delavirdine, amprenavir and abacovir are more common causes of rash. Stevens-Johnson Syndrome

'Lipodystrophy' - Fat redistribution on antiviral medication



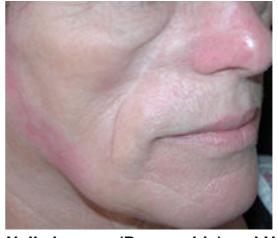

Nail changes (Paronychia) and Hair loss Indinavir