

Look at the following lesions:



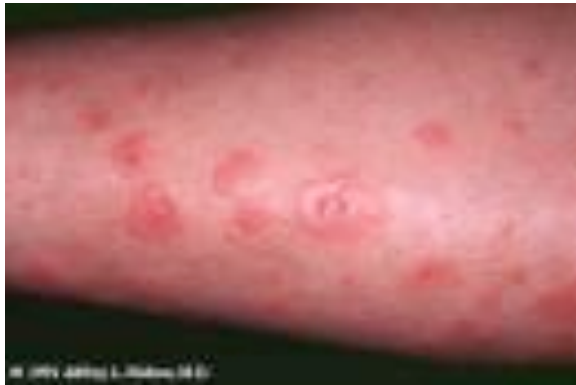

This lady attends the department with this rash on both shins.

What is the rash? (1)

Erythema Multiforme

List 4 associated causes. (2)

Drugs: Barbiturates, Sulphonamides

Infections: Herpes, mycoplasma, Orf

Collagen disorders

Idiopathic 50%

What is this condition called in its more severe form and what is the drug of choice in its treatment? (2)

Stevens-Johnson syndrome: effects mouth, genitalia, bronchial tree and eyes with fever.

Treatment is high dose steroids

Another patient presents to minors with this painful rash on his shins



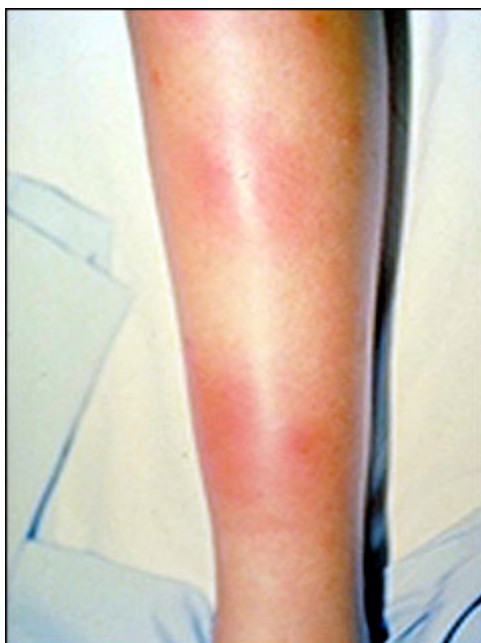

What is the rash? (1)

Erythema nodosum

Name 4 conditions which are associated with this condition?(2)

Sarcoid

Drugs: sulphonamides, OCP and dapsone

Bacterial Infections: Streptococcus, mycobacterium-TB and Leprosy)

Also UC, Crohns, Leptospirosis

Name 4 other cutaneous manifestations of systemic disease. (2)

Pretibial myxoedema (Hyperthyroid)

Striae (Cushings)

Spider nevi, palmar erythema (liver disease)

Necrobiosis lipoidica. Granuloma annulare (DM)

Pyoderma Gangrenosum (UC, Crohns, RA)

Rheumatoid nodules (RA)

Acanthosis nigricans, dermatomyositis (Malignancy)

Dermatitis herpetiformis (Coeliac)

Erythema Chronicum Migrans (Lyme disease)

And many, many more.....