

A 30-year-old man is brought to your Emergency Department complaining of a red left eye. The right eye is normal.



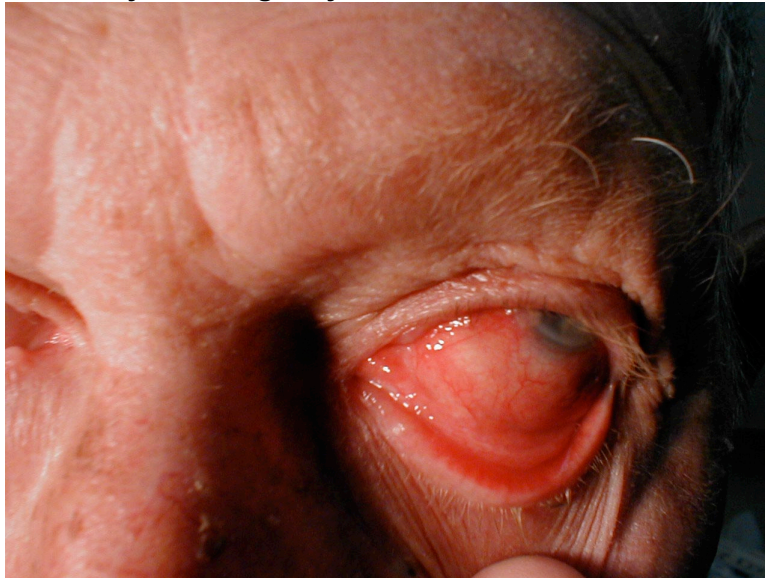

Part A

Give 4 key areas in the history which are of importance. For each area give 2 specific examples of important positive points you may elicit which help in the differential diagnosis of red eye. (4 Marks)

Part Bi

What is the diagnosis and the underlying causative agent? (2 marks)

Diagnosis:

Causative agent:

Part Bii

Name 2 things you would do to manage this condition? (2 marks)

1)

2)

Part C

Name 2 non-traumatic causes of a painful red eye that are a threat to vision?
(2 Marks)